

Appendix

Anatomy Review

AMPATH Surgical App

Bowel Anatomy



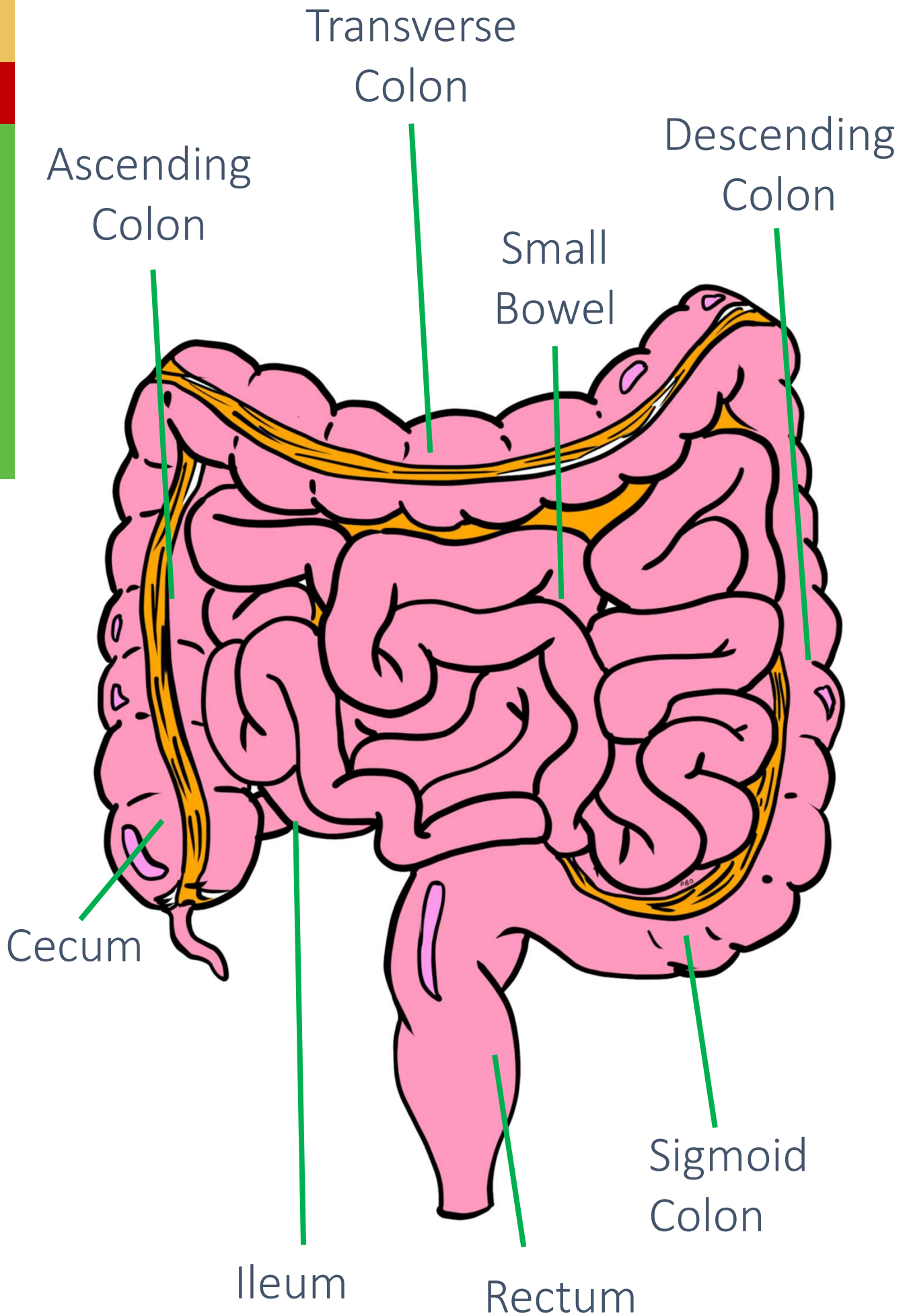

Bowel Anatomy



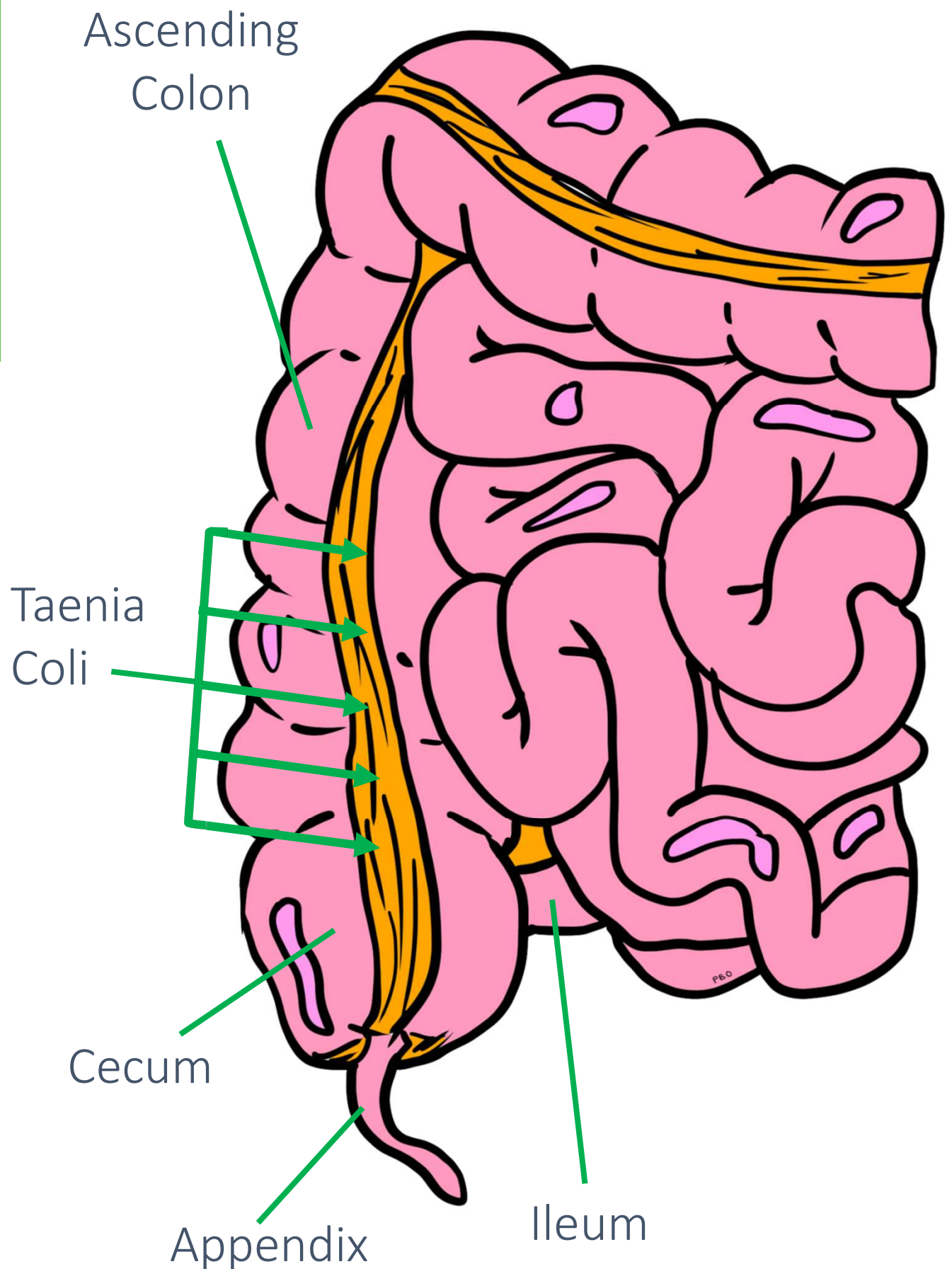

Appendix Anatomy



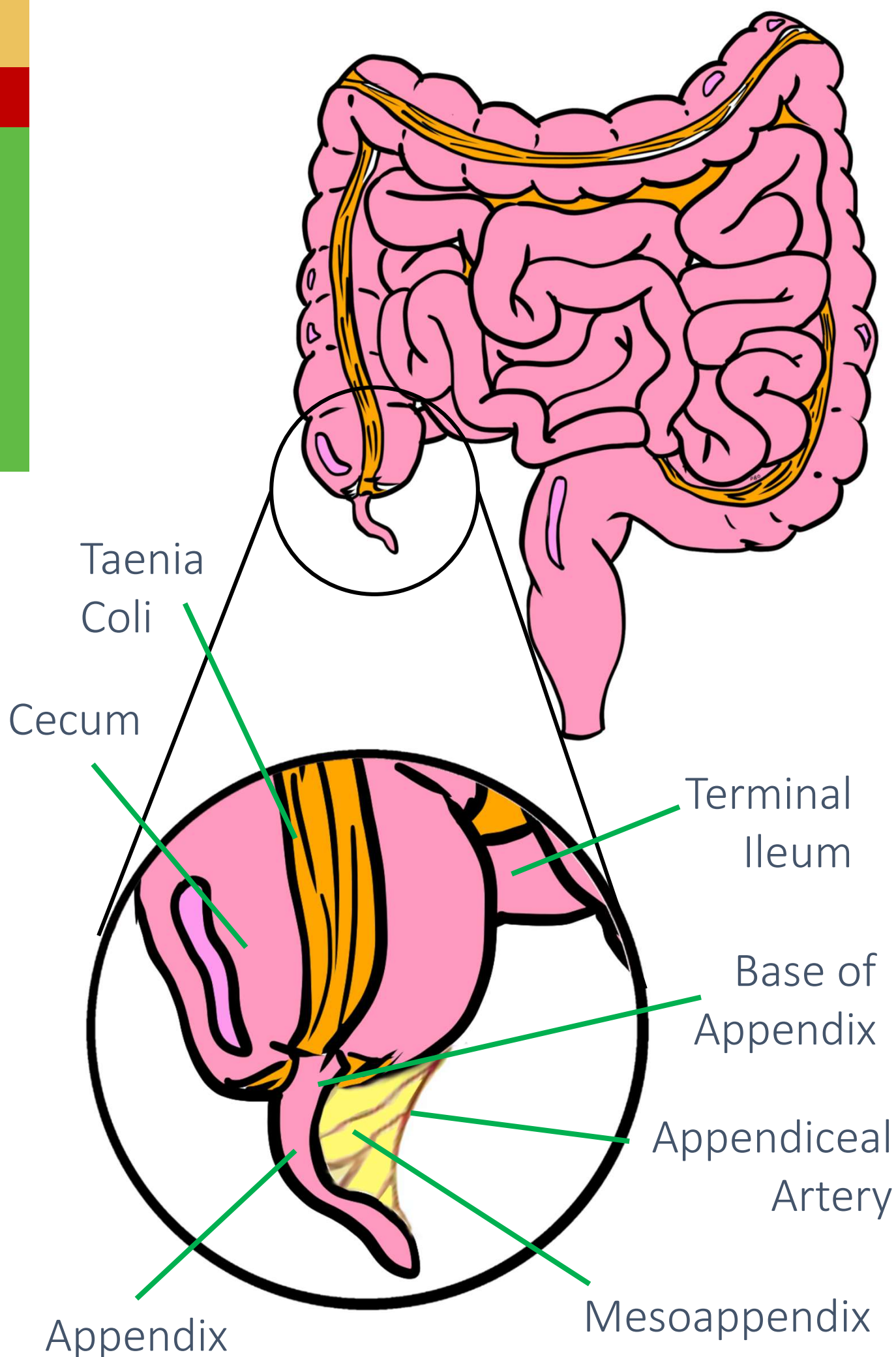

Positions of the Appendix



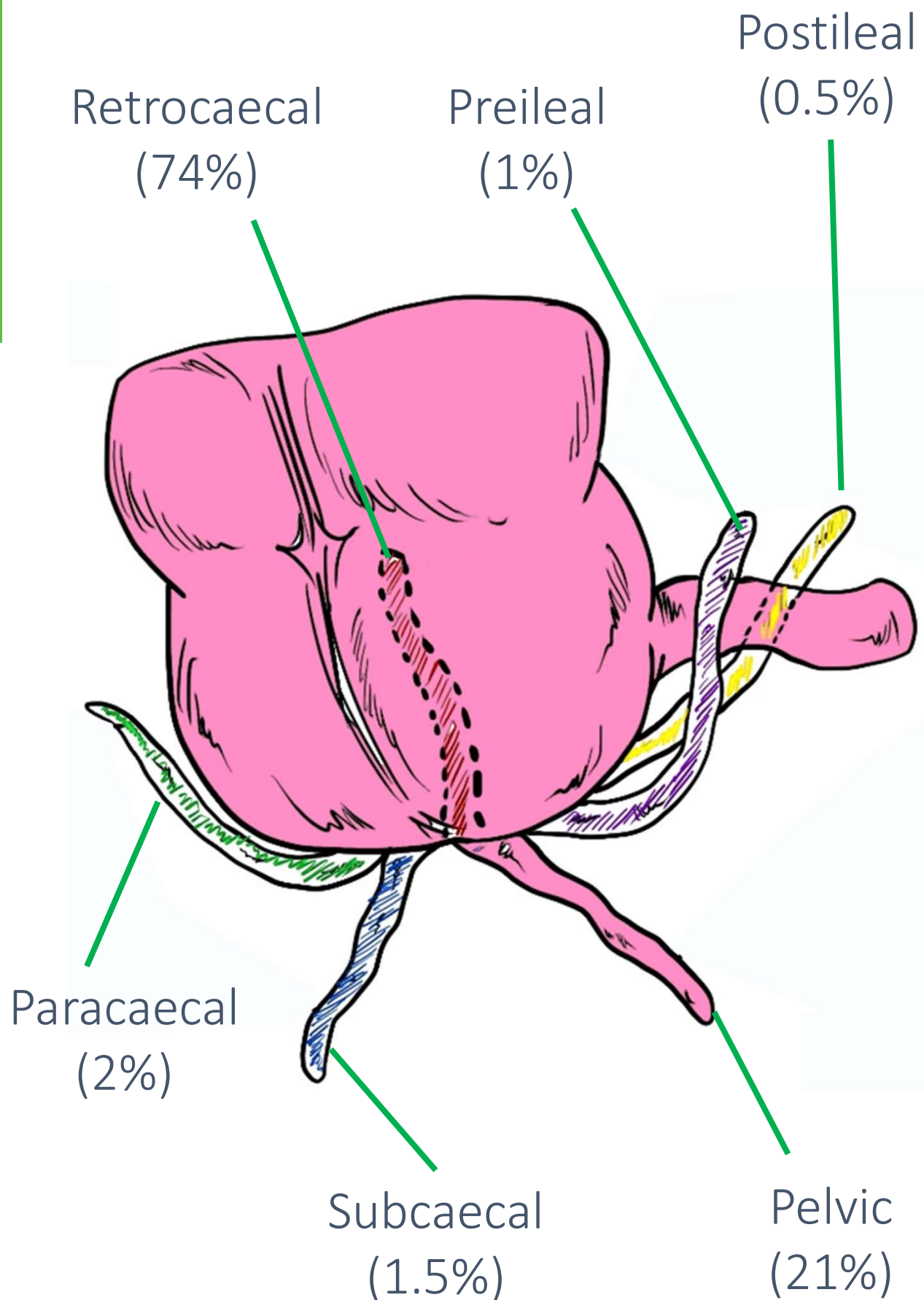

Appendicitis



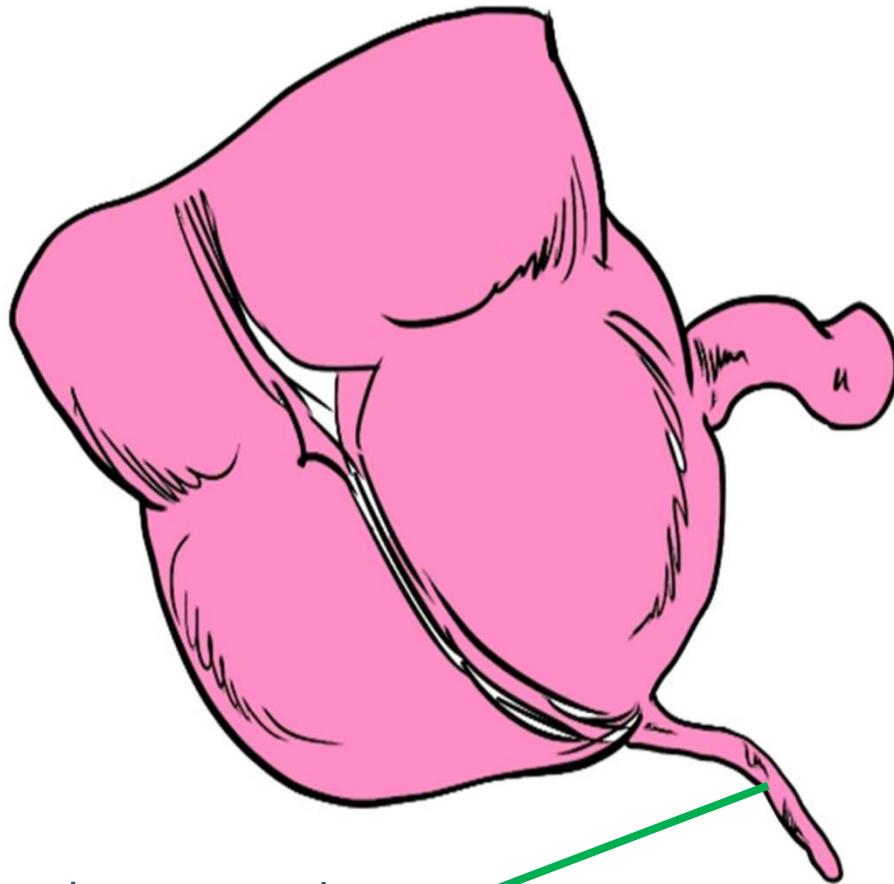

Normal Appendicitis



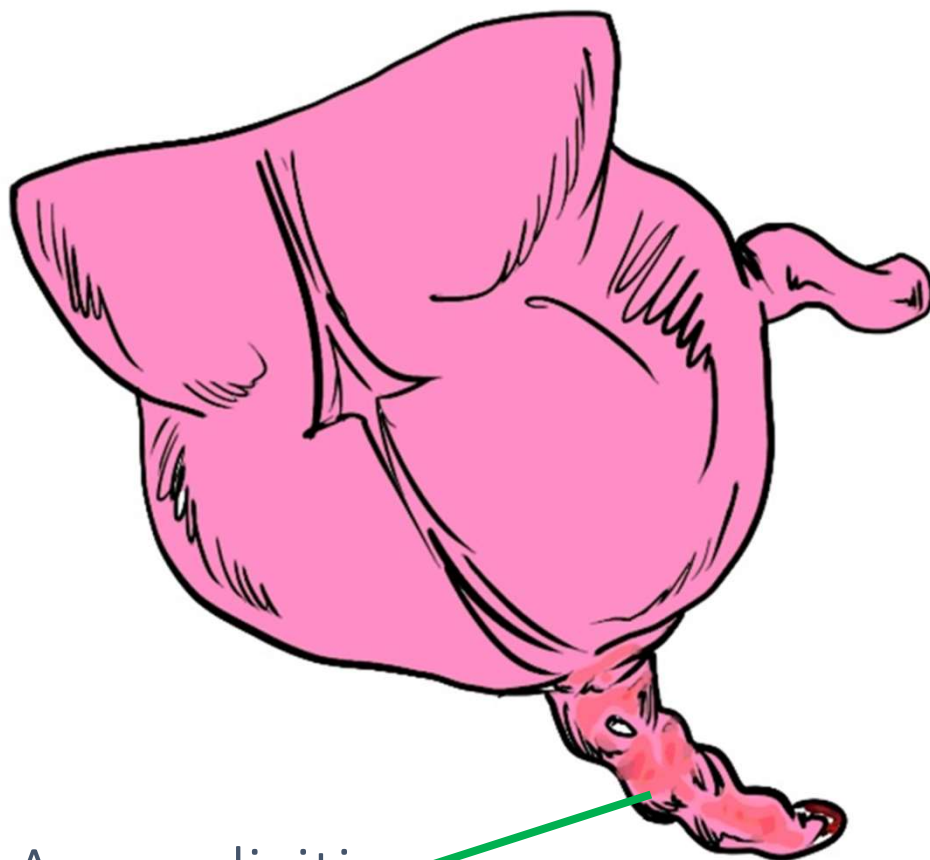

Appendicitis

Microscopic Appearance of an Appendicitis

- Neutrophilic infiltrates in the wall of the appendix
- Congested serosa
- Hyperemia of mucosa

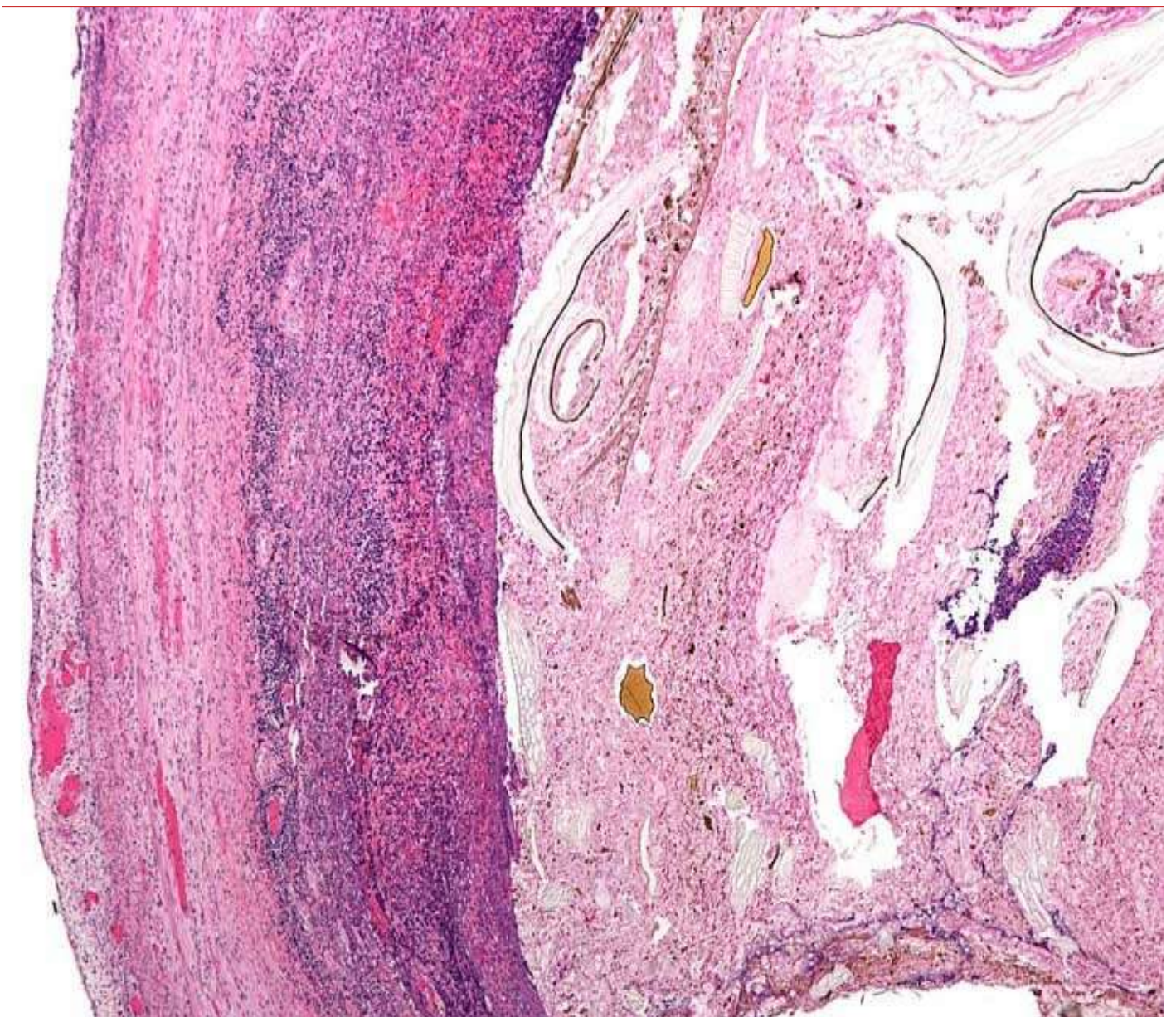

Image from Wikimedia Commons